# **REVIEW ARTICLE**

# Acetazolamide as a vasodilatory stimulus in cerebrovascular diseases and in conditions affecting the cerebral vasculature

G. Settakis<sup>a</sup>, C. Molnár<sup>b</sup>, L. Kerényi<sup>a</sup>, J. Kollár<sup>c</sup>, D. Legemate<sup>d</sup>, L. Csiba<sup>a</sup> and B. Fülesdi<sup>b</sup> Departments of <sup>a</sup>Neurology, <sup>b</sup>Anesthesiology and Intensive Care, and <sup>c</sup>Radiology, Health and Medical Science Center, University of Debrecen, Debrecen, Hungary; and <sup>d</sup>Department of Vascular Surgery, Academic Medical Center, Amsterdam, The Netherlands

# Keywords:

acetazolamide, cerebral hemodynamic studies, cerebrovascular reactivity and reserve capacity, single photon emission computed tomography, transcranial Doppler Pathologic processes affecting the brain vessels may damage cerebral vasodilatory capacity. Early detection of cerebral dysfunction plays an important role in the prevention of cerebrovascular diseases. In recent decades acetazolamide (AZ) has frequently been used for this purpose. In the present work the mechanism of action and the previous studies are reviewed. The authors conclude that AZ tests are useful in cerebrovascular research. Further investigations are recommended to prove how impaired reserve capacity and reactivity influence the stroke risk in patients and whether these tests may indicate therapeutic interventions.

Received 30 November 2002 Accepted 6 June 2003

Cerebrovascular reserve (CVR) can be measured using acetazolamide (AZ), a vasodilatory agent. In the following review we present the mechanisms involved in CVR, and we discuss relevant data on methods to measure CVR with AZ, the mechanisms of action and possible uses under clinical circumstances.

# The importance of autoregulation and vasoreactivity testing

# Regulation of cerebral arteriolar tone

An adequate function of the cerebral arterioles is essential in regulating cerebral blood flow (CBF). Several factors are known to play a key role in determination of the brain arteriolar tone. The most important ones amongst them are summarized in Fig. 1. These factors exert their action either through increasing the production of nitric oxide, resulting in vasodilation or through an overproduction of the vasoconstrictor endothelin. Cerebral arterioles are involved both in autoregulation and metabolic regulation of the brain; therefore, they can be considered as common actors of these two physiologic mechanisms.

*Cerebral autoregulation* is the inherent ability of the brain circulation to maintain a constant blood flow over wide ranges of CPP. *Metabolic regulation* tailors local and general circulation of the brain parenchyma

to the actual metabolic needs. The most important triggering factors of metabolic regulation are the partial pressures of oxygen and CO<sub>2</sub>, the pH and the concentration of ADP and ATP of the brain parenchyma. Vasomotor reactivity is defined as the vasodilation capacity of cerebral arterioles to external stimuli, such as increasing extracellular pCO<sub>2</sub> and decreasing extracellular pH. The correlation between cerebral autoregulation, metabolic regulation and vasomotor reactivity seems to be close, most probably all these mechanisms exert their action through cerebral resistance vessels (arterioles). In other words, autoregulation and metabolic regulation testing allow information about the complex vasodilatory and vasoconstrictory mechanisms of cerebral arterioles during physiologic stimuli (alterations in systemic blood pressure and metabolic factors). In contradiction: assessment of vasomotor reactivity measures, how resistance vessels react to exogenic vasodilatory stimuli.

# Changes of cerebral arteriolar function in pathologic conditions

The dilation of the brain resistance vessels depends on the following factors:

# Mean arterial blood pressure

The autoregulation has a lower and an upper limit. Lowering the perfusion pressure below this limit does not result in further vasodilation and the CBF decreases with decreasing CPP. Until a certain limit, increasing of the oxygen extraction fraction maintains normal oxygen supply (Kanno *et al.*, 1988; Powers, 1991). However, further decrease in the CBF leads to hypoxic

Correspondence: Béla Fülesdi, Department of Anesthesiology and Intensive Care, University of Debrecen, H-4012 Debrecen, Nagyerdei krt. 98. Hungary (fax: 36-52-453590; e-mail: fulesdi@jaguar.dote.hu). Support: The work was supported by the grant ETT 13 NO/0-24/0001 (Hungarian Ministry of Health).

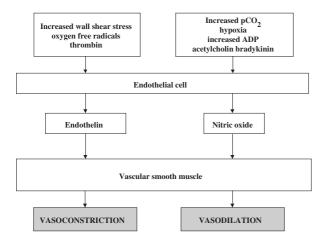

#### Figure 1

brain damage (pathomechanism of hypoxic brain damage, e.g. after cardiac arrest or in shock situations). Furthermore, increasing the perfusion pressure above the upper limit of autoregulation results in an intraluminal pressure rise in the arterioles and brain edema may develop (pathomechanism of hypertensive encephalopathy).

# The condition of the large cerebral arteries and that of the collateral pathways

A hemodynamically significant stenosis or occlusion in the large cerebral arteries may result in a pressure drop distal to the occlusive lesion. In this case, the perfusion pressure ipsilateral to the lesion depends on the capacity of the collateral flow (Ringelstein et al., 1983; Mendelow et al., 1987; Schneider et al., 1988; Schomer et al., 1994). If the collateral supply is insufficient, the resistance vessels dilate locally to keep the CBF constant. However, this vasodilation has a maximal limit, and further decreases in the CPP (e.g. sleep, orthostatic conditions, and hypotensive anesthesia) might be critical for cerebral perfusion (Brierly and Cooper, 1962; Millar-Craig et al., 1978; Ruff et al., 1981). If a strong autoregulatory response is present, in the case of perfusion pressure decrease, no or only minimal further dilatation is possible: the autoregulatory capacity is exhausted. Distal to a cerebral vasospasm after subarachnoidal hemorrhage a similar process may occur. Thus, the resistance arterioles become dilated due to the underlying process, and an external vasodilatory stimulus will not be able to enhance further vasodilation or at least not in the magnitude that is expected under normal conditions.

#### The condition of the resistance vessels

Pathologic processes, damaging the small resistance vessels (arteriolosclerosis, diabetic microangiopathy,

and autoimmune vasculopathies), may diminish the vasodilatory capacity (De Chiara *et al.*, 1993; Csepany *et al.*, 1994). Furthermore, autoregulatory vasoconstriction of the resistance vessels due to increased perfusion pressure in hypertension may cause a slower and smaller vasodilatory response (Ficzere *et al.*, 1997).

In order to maintain a constant blood supply to the brain parenchyma, the vasodilatory response has to fulfill two demands: it should be sufficiently large and it should be fast enough.

Hence, a vasodilatory test must be able to assess both the time course (cerebrovascular reactivity, CR) and the magnitude (CVR capacity, CRC) of the vasodilatory response.

#### Why acetazolamide?

Various stimuli have been used so far to elicit the reactivity of the cerebral vasculature: e.g. lowering or increasing the blood pressure, cognitive tasks (Droste et al., 1989), CO<sub>2</sub> inhalation (Widder et al., 1994), breath holding and hyperventilation tests (Settakis et al., 2002), and ACZ testing (Sorteberg et al., 1989). The methods most frequently used for the assessment of CVR are CO<sub>2</sub> inhalation and intravenous administration of AZ. During the measurement of CO<sub>2</sub> reactivity, hypercapnia is induced by inhaling a mixture of 2–5%  $CO_2$  in 95–98% oxygen. After stabilization of the endtidal CO<sub>2</sub> concentration – as determined by capnograph - CBF measurement can be performed (Kleiser and Widder, 1992; Ringelstein et al., 1992). Using positron emission tomography (PET) a good correlation can be detected between CO<sub>2</sub> reactivity values and oxygen extraction fraction (Herold et al., 1988). Comparative investigations show a good correlation when comparing CO<sub>2</sub> inhalation and AZ test results (Ringelstein et al., 1992; Dahl et al., 1994).

The advantages and disadvantages of these two tests are as follows:

#### Administration and dosage

 $CO_2$  is a more physiologic stimulus compared with AZ. Furthermore,  $CO_2$  inhalation allows CBF measurements on different  $CO_2$  concentrations. Intravenous administration of 1000 mg AZ achieves a supramaximal dilative effect on resistance arteries. However, using AZ, the time course of the vasodilatory answer can also be investigated. A 20-min vasodilatory effect of AZ is ideal for hemodynamic studies.

#### Patient cooperation

 $CO_2$  inhalation method needs patient cooperation during the investigation (respiratory work). AZ tests can also be performed in non-cooperating patients.

### Contraindications

 $CO_2$  inhalation is not performed in patients suffering from obstructive respiratory diseases. Some contraindications of AZ administration are sulphonamid allergy, raised intracranial pressure (Wilkinson, 1989), and severe hepatic or renal diseases.

# Side effects

Whilst CO<sub>2</sub> inhalation may cause gasping and fear of death, in case of AZ administration no respiratory discomfort is described (Ringelstein *et al.*, 1992). The side effects of AZ are mild (paresthesias of the extremities and of the face – especially around the mouth and tongue – light headedness, and a short lasting, mild diuretic effect), transient and well tolerated by the majority of patients.

#### Equipments

Both cerebrovascular reactivity after  $CO_2$  and AZ can be investigated using transcranial Doppler (Dahl *et al.*, 1992), single photon emission computed tomography (SPECT) (Kreisig *et al.*, 1987; Chollet *et al.*, 1989; Burt *et al.*, 1992; Knop *et al.*, 1992; Steiger *et al.*, 1993) or PET (Herold *et al.*, 1988; Dahl *et al.*, 1994). Phasecontrast magnetic resonance tomography is also a suitable method for detecting changes in the CBF after vasodilatory stimulus (Patrick *et al.*, 1996). For the  $CO_2$  test a further equipment (capnograph) is needed for measuring the end-tidal  $CO_2$  concentration.

Taking all advantages and disadvantages into account, in our opinion AZ has more advantages compared with  $CO_2$  inhalation method for eliciting cerebrovascular responses.

#### Acetazolamide: mechanism of action

Acetazolamide is a reversible inhibitor of the enzyme carbonic anhydrase. The enzyme catalyzes the following reaction:

$$CO_2 + H_2O = H_2CO_3 = H^+ + HCO_3^-$$

This enzyme was first described by Rougton in the early 1930s in erythrocytes. Since that time it was found to be present in many other tissues: kidney, gastric mucosa, eyes, and the nervous system. AZ increases CBF by the dilatation of the arterioles (Mithoefer *et al.*, 1957; Severinghaus and Cotev, 1968). However, the mechanism of vasodilation is still unknown, although it is ascribed to metabolic changes induced by AZ and the direct effect of AZ on cerebral vessels.

#### Metabolic changes induced by acetazolamide

Most common metabolic changes reported after AZ administration are: increase in extracellular  $pCO_2$ , and decrease in extracellular pH and end-tidal  $pCO_2$ 

(Vorstrup et al., 1984; Bickler et al., 1988a,b). These phenomena can be explained by the following theory, suggested by Vorstrup (Vorstrup et al., 1989): CO<sub>2</sub> and water, produced by glycolysis are transformed into H<sup>+</sup> and  $HCO_3^-$  by carbonic anhydrase, located in the erythrocytes. If the dissociation into  $H^+$  and  $HCO_3^-$ (and with that the transport in the blood) is blocked by AZ, a carbonic acidosis will result. Carbonic acid crosses the erythrocyte membrane easily, resulting in an increase in the extracellular carbonic acid level. This enzyme has also been found at the external surface of the glial cells (Giacobini, 1962), so it is possible that AZ exerts its effect in the brain not only through erythrocyte carbonic anhydrase, but also by direct inhibition of carbonic anhydrase in the glial cells. For this reason, some investigators looked for, but could not prove (Vorstrup et al., 1989) or only a moderate (Kjällquist et al., 1969; Heuser et al., 1975; Grieb, 1990) intracellular acidosis after AZ. In the lungs carbonic anhydrase transforms  $H^+$  and  $HCO_3$  into  $CO_2$  and water. Using AZ this reaction is also blocked. This could explain the decrease in end-tidal CO<sub>2</sub>, extracellular pH, and the increase in extracellular pCO<sub>2</sub> following AZ administration.

Both extracellular pH and  $pCO_2$  play an important role in the dilation of small cerebral vessels. West *et al.* (1992) reported a pH-dependent mechanism regulating Ca-channels in the brain arteries and it is probable that a decrease in extracellular pH could be an important factor in the vasodilation induced by AZ. Although this concept seems to be acceptable for explaining metabolic changes and the mechanism of vasodilatation, some investigators reported about unaltered or decreased extracellular pCO<sub>2</sub> levels, whereas others could not find any decrease in the extracellular pH or changes in the respiration after AZ administration (Hauge *et al.*, 1983).

It remains unclear as to whether carbonic anhydrase blockade in the glial cells plays a role in the vasodilatative effect after AZ administration. AZ passes the blood-brain barrier very slowly and the increase in CBF starts after 2 min (Hauge *et al.*, 1983). Thus, it seems to be unlikely that this mechanism plays an important role in fast vasodilation.

#### Direct effect of acetazolamide on cerebral vessels

In recent years carbonic anhydrase has been detected in the wall of small brain arterioles and arteries (Ridderstrále and Hanson, 1985). Theoretically it may be possible that the vasodilatory effect is related to the direct inhibition of the enzyme in the vessels. However, there is no experimental evidence for the existence of such a mechanism.

According to Hauge *et al.* (1983), who found no alterations in the arterial pCO<sub>2</sub>-level, in respiration and

in the extracellular pH after administration of 500 mg AZ intravenously (the enzyme was not fully inhibited), the increase in CBF is unrelated to carbonic anhydrase inhibition. They presumed a direct effect of the drug on the smooth muscle of the vessel wall.

### Dose dependency and kinetics of action

Several investigators have described a dose-dependent vasodilatative effect. Huang *et al.* (1988) found that 250 mg AZ given orally did not alter the flow in the carotid and vertebral arteries of healthy volunteers. Hackett found the same result after intravenous administration of 250 mg AZ. Hauge *et al.* (1983) reported 75% increase in the carotid artery flow velocity after intravenous infusion of 500 mg AZ. However, the same oral dose did not alter CBF (Lassen *et al.*, 1987). A significant increase in the CBF was detected in humans after administering 1000 mg of AZ, both orally and intravenously (Friberg *et al.*, 1990). A dose over

1000 mg does not result in further increase in CBF (Kreisig *et al.*, 1987). When 1 or 2 g of AZ was administered no significant difference was found (Dormehl *et al.*, 1993). On the contrary, Dahl *et al.* (1995) pointed out that at least a dose over 15 mg/kg body weight (corresponding to 1200 mg in a patient weighing 80 kg) is needed for obtaining the maximal vasodilatory effect. They also detected a significant correlation between the serum concentration of AZ and the maximal increase in CBF velocity. The maximal increases in CBF during AZ testing are summarized in Table 1.

An intravenously administered dose of 1000 mg AZ was widely used in a majority of vasoreactivity tests. A significant increase in CBF after AZ administration was found at 2 min using continuous-wave Doppler (Hauge *et al.*, 1983). The vasodilatory effect reaches its maximal level at 10–12 min after injecting the drug. Some investigators observed a plateau between 10 and 30 min (Ringelstein *et al.*, 1992; Dahl *et al.*, 1995), whilst others found the maximal increase in CBF at approxi-

Reference	Method	Increase in cerebral blood flow/velocity (%)
Posner and Plum (1960)	N <sub>2</sub> O method	90
Ehrenreich et al. (1961)	N <sub>2</sub> O method	65
Hauge et al. (1983)	ICA blood flow velocity, Doppler	75
Vorstrup et al. (1984)	<sup>133</sup> Xe inhalation	70
Kreisig et al. (1987)	<sup>133</sup> Xe SPECT	25
Sullivan et al. (1987)	<sup>133</sup> Xe inhalation DSPECT	66
Leinsinger et al. (1988)	<sup>133</sup> Xe DSPECT	25
Bonte et al. (1988)	<sup>133</sup> Xe SPECT	30
Sunada et al. (1988)	TCD	24
Sorteberg et al. (1989)	TCD	36-42
Piepgras et al. (1990)	TCD	40
Sabatini et al. (1991)	<sup>133</sup> Xe DSPECT	1.45
Vorstrup et al. (1992)	<sup>133</sup> Xe SPECT	51
Ringelstein et al. (1992)	TCD	50
Sbarigia et al. (1993)	TCD	27
Chimowitz et al. (1993)	TCD	28-34
Kashimada et al. (1994)	Phase contrast magnetic resonance	57
Dahl et al. (1994)	<sup>133</sup> Xe DSPECT	29-30
	TCD	34-35
Hashikawa et al. (1994)	<sup>123</sup> I-AMP SPECT	50
Ulrich et al. (1995)	<sup>133</sup> Xe inhalation	32
	TCD	36
Valikovics et al. (1996a)	TCD	30-60, age-dependent
Müller et al. (1995)	TCD	64
Karnik et al. (1996)	TCD	49 (females)
		38 (males)
Patrick et al. (1996)	Phase contrast magnetic	45
	resonance abnormalities	
	TCD	39
Gambhir et al. (1997)	PET	49
Fülesdi et al. (1997)	TCD	64

 
 Table 1 Maximal percentage increase in cerebral blood flow and cerebral blood flow velocity after administration of acetazolamide depending on the method used

SPECT, single photon emission computed tomography; DSPECT, Dopper single photon emission computed tomography; TCD, transcranial Doppler; PET, position emission tomography.

mately 15 min, followed by a moderate decrease (Hamann *et al.*, 1996). Dahl *et al.* (1995) observed a 68% decrease in velocity to the highest level at 45 min, whereas Hauge *et al.* (1983) reported a 50% decrease of the maximum at 95 min after administering AZ. Two days after administration of AZ, no CBF change could be detected (Friberg *et al.*, 1990).

#### Age dependency

Comparative investigations in healthy volunteers proved that CVR is an age-dependent parameter. When assessing CVR between 20 and 70 years, the extent of AZ-induced CVR was the greatest in the 31–40-year age group and the smallest in the 61–70-year age group (Valikovics *et al.*, 1996b).

#### Gender differences

Karnik *et al.* (1996) detected an increased vasodilatory response to AZ in women in a series of 36 healthy subjects as did Valikovics *et al.* (1996b) and Oláh *et al.* (2000). Women before menopause responded with higher CVR than age-matched men but this difference was not present when comparing CVRs in females after menopause and men of similar age (Oláh *et al.*, 2000).

# In what clinical situations may the AZ tests be useful?

#### Occlusive cerebrovascular diseases

The majority of the AZ studies were performed in patients with severe stenosis or occlusion of the carotid and large cerebral arteries. Although The EC-IC Bypass Study Group (1985) did not prove the beneficial effect of EC-IC bypass surgery, it cannot be excluded that patients with insufficient collateral supply may benefit from bypass surgery (Barnett *et al.*, 1987; Hayners *et al.*, 1986; Ishikawa *et al.*, 1992; Yamashita *et al.*, 1992). AZ tests might be of significant value in diagnosing this patient group. It may also be helpful in the decision making by surgical intervention of an asymptomatic carotid Endarterectomy Trial Collaboration, 1991).

Correlation between impaired CRC and stroke incidence Patients with internal carotid artery occlusion have a yearly incidence of stroke between 2 and 8% (Dyken *et al.*, 1974; Furlan *et al.*, 1980; Norrving *et al.*, 1981; Cote *et al.*, 1983; The EC-IC Bypass Study Group, 1985). Several authors reported higher stroke risk in patients with an impaired CRC in occlusive cerebrovascular diseases. Kleiser and Widder (1992) investigated 85 patients with CO<sub>2</sub> inhalation and found a 55% risk for cerebral ischemic events during a follow-up of  $38 \pm 15$  months in the group with an exhausted CRC. Powers et al. (1989b) found a 29% stroke rate in a 1-year follow-up in patients with internal carotid artery occlusion by PET study. AZ tests assessing CRC provided similar results: 27% of the patients with impaired, and 3% with normal CRC suffered from stroke during an 18-month follow-up (Durham et al., 1991), whilst Yonas et al. (1993) found a 36% stroke risk in the impaired group. Gur et al. (1996) confirmed that cerebral ischemic events occurred more frequently in patients with asymptomatic, significant internal carotid artery stenosis and impaired cerebrovascular reactivity than in those with normal reactivity. Hasegawa and Yamaguchi (1993), in a prospective long-term followup AZ study in 76 patients with significant stenosis or occlusion of the large cerebropetal arteries, did not detect a poor prognosis in case of impaired CRC. The majority of the ischemic events occured in the first months after ICA occlusion (Kleiser and Widder, 1992; Yonas et al., 1993). Kuroda et al. (2001) performed a prospective, longitudinal <sup>133</sup>Xe-SPECT AZ stress test study in medically treated patients suffering from internal carotid artery and middle cerebral artery occlusions with a follow-up of 42.7 months. They concluded that the risk of ipsilateral strokes was higher in patients with decreased CVR, indicating that subgroups of patients with higher risk of ischemic stroke may be identified if they are medically, but not surgically, treated.

Generally, CBF is decreased in the occluded side in patients with carotid artery occlusion even at rest (Schneider et al., 1988; Holzschuh et al., 1991; Dahl et al., 1992; Chimowitz et al., 1993). There is not always a CBF difference between affected and non-affected hemispheres at rest in patients with carotid stenosis (Sullivan et al., 1987; Russell et al., 1990; Burt et al., 1992; Chimowitz et al., 1993). AZ administration both in patients with significant carotid stenosis and occlusion causes a focal rCBF decrease in the majority of patients (Vorstrup et al., 1986; Hojer-Pedersen, 1987; Sullivan et al., 1987; Batjer et al., 1988; Lord et al., 1988; Gratzl et al., 1990; Piepgras et al., 1990; Cikrit et al., 1992; Hasegawa et al., 1992; Lord et al., 1992; Rosenkranz et al., 1992; Yamashita et al., 1992; Demarin et al., 1993; Nighoghossian et al., 1994) and reduced vasomotor reactivity is also present in the ophthalmic artery ipsilateral to the significant stenosis (Bornstein et al., 2000). Orosz et al. (2002) compared CVR asymmetry in symptomatic and asymptomatic carotid stenoses and occlusions. They found that asymmetry index of CVR was near to 1 only in cases of asymptomatic, hemodynamically significant carotid stenoses, indicating that vascular reserve to AZ was of similar magnitude in the affected and non-affected hemispheres. In contrast to this, significant side asymmetries of CVR were detected amongst patients with asymptomatic occlusions and symptomatic stenoses and occlusions. Several studies proved that revascularization procedure leads to an increase in CBF and CRC in patients with significant stenoses and occlusions (Leblanc *et al.*, 1987; Schroeder *et al.*, 1987; Vorstrup *et al.*, 1987; Batjer *et al.*, 1988; Russell *et al.*, 1990; Ramsay *et al.*, 1991; Yamashita *et al.*, 1991; Cikrit *et al.*, 1992; Demarin *et al.*, 1993; Hartl *et al.*, 1994; Barzó *et al.*, 1996; Karnik *et al.*, 1996; Wiart *et al.*, 2000).

# Clinical significance: contradictory opinions

Only few studies have used hemodynamic criteria in the selection of patients for revascularization procedures. Using PET, Powers et al. (1989b) investigated 30 patients with abnormal hemodynamics caused by a more than 75% stenosis or occlusion of the carotid arteries. They found no differences in a 1-year stroke incidence in the operated and conservatively treated group. Hayners et al. (1986) investigated the efficacy of EC-IC bypass in patients with ophthalmic collaterals, but could not detect any benefit in the operated group. Using AZ, Kuroda et al. (1993) reported on a lower stroke risk after EC-IC bypass in a patient group with preoperatively impaired CRC or impaired CRC and decreased rCBF as measured with AZ-SPECT. However their group was small (32 patients), no randomization was performed and no sufficient number of controls was available. A similar result was published by Ishikawa et al. (1992) using PET. Because of the same insufficiencies (no randomization and small number of investigations) the clinical validity of these results are questionable.

Thus, it generally seems to be true that CRC is impaired distally to significant occlusive lesions of the large cerebral arteries and surgical revascularization improves cerebral vasodilatory responses. However, it should be noted that there are also some contradictory data.

*Criteria for patient selection.* These vary widely between different studies. Two sets of criteria may be recognized: anatomic criteria (severity of occlusive lesion) and functional criteria (reaction to hemodynamic provocations).

Anatomic criteria. One group of investigators examined only patients with internal carotid artery occlusions, others studied a heterogenous group (ICA occlusion, ICA stenosis, MCA stenosis, and occlusion). According to Powers *et al.* (1987, 1989a), the CRC in hemodynamically significant stenosis or occlusion of the internal carotid artery depends only on sufficient collaterals and is independent of the severity of the occlusive lesion. Others found that impairment of CRC is most severe in patients with carotid artery obstruction, moderately severe in case of hemodynamically significant carotid stenosis, and non-significant carotid stenosis leads to no or only mild decrease in the CRC (Chimowitz *et al.*, 1993).

*Functional criteria.* Powers *et al.* (1987, 1989a) and Powers (1991) were the first to indicate that protective mechanisms of cerebral autoregulation are organized in a stepwise fashion: mild decrease in CPP causes vasodilation of the small vessels, maintaining a normal CBF (stage 1). In this stage hemodynamic tests will show a normal CBF at rest, and a focally decreased CRC after AZ stimulation. If the CPP decreases further, the autoregulatory vasodilatation becomes insufficient to maintain even the normal CBF at rest, and after AZ there is no or only a borderline CRC detectable (stage 2). In some cases a focal decrease in the CBF after vasodilatory stimulus may occur (steal phenomenon) (Vorstrup *et al.*, 1986, 1992).

A reduced CRC may be normalized in some patients without any surgical intervention during follow-up (Kleiser and Widder, 1992; Hasegawa and Yamaguchi, 1993; Widder *et al.*, 1994).

The initially increased CBF decreases during long term follow-up after EC-IC bypass surgery (Holzschuh *et al.*, 1991).

PET studies have shown that revascularization increases the CBF/CBV ratio, but does not alter cerebral oxygen metabolism of the brain tissue (Leblanc *et al.*, 1987).

# Perspectives in the future: trials are necessary

To date, whether hemodynamic parameters can be used to indicate surgical revascularization (EC-IC bypass or endarterectomy) is a matter of debate. There is convincing evidence suggesting that severely impaired cerebrovascular reactivity predicts the risk of ipsilateral stroke and transient ischemic attacks (TIAs) in carotid artery occlusion and asymptomatic stenosis (Silvestrini et al., 2000; Markus and Cullinane, 2001). Prospective, randomized trials using strict selection criteria and based on long-term follow-up with relevant outcome parameters can answer the question whether revascularization will reduce the stroke risk in patients with exhausted cerebrovascular reactivity. Essential features of such a study should be: precise description of the severity of the occlusive lesion and collateral pathways, the use of well-described and standardized hemodynamic criteria, and the use of valid outcome measures in terms of mortality and functional recovery.

Cerebrovascular reserve capacity decreases in acute stages of hypertensive putaminal hemorrhages. Kitahara *et al.* (1996) showed that CVR increases after surgical evacuation of the hematoma, with a recovery to the normal level in the subacute and chronic phase. Whether decreased CVR in the acute stage is indicative of surgical intervention remains unknown.

# Vasospasm after aneurysmal subarachnoid hemorrhage

The diagnosis of vasospasm after subarachnoid hemorrhage is important because it is believed that it may help in decision making, whether an intervention is necessary, and may be useful in post-operative management. AZ test is an indicator of vasospasm. Low perfusion areas on the SPECT after AZ correlate well with the severity of ischemia: 77% of the patients with Hunt and Hess grades I and II, and every patient with grades III-V showed low perfusion areas. Therefore, AZ tests may help in timing surgery and in the follow-up of patients after the operation (Mourier et al., 1991; Shinoda et al., 1991; George et al., 1992). Many years after vasospasm due to aneurysmal subarachnoid hemorrhage, CVR is similar to that measured in age-matched controls, indicating that after resolution of the vasospasm vasoreactivity also returns to its normal level (Kitahara et al., 1996; Szabó et al. 1997).

# Hypertension

Chronic hypertension results in a damage of the small vessel wall. It is supposed that decreased vasodilatory ability of the cerebral arterioles is caused by hypertensive vasculopathy; therefore, vasodilatory testing may detect early damages in the small vessel wall structure and may be helpful in selecting the optimal antihypertensive treatment. Previous cerebrovascular reactivity test using CO<sub>2</sub> as vasodilatory stimulus (Maeda et al., 1994) suggested a negative correlation between cerebrovascular reactivity and severity of hypertension, referring to an arteriolar dysfunction. Ficzere et al. (1997) investigated the CRC in 25 hypertensive patients without any neurologic deficit and found a significantly slower reaction to AZ in this patient group when compared with normal controls. The maximal percentual velocity increase after AZ (CVR) was also significantly lower in the hypertensive group than in normotensive subjects.

# **Diabetes mellitus**

Diabetes leads to vascular complications. Both small and large vessel disease may occur. Earlier studies with CO<sub>2</sub> inhalation showed a diminished cerebrovascular reactivity in diabetic patients (Bentsen et al., 1975). Similar results were found after AZ stimulation in insulin-dependent diabetes mellitus patients. In type 1 diabetic patients a significantly decreased CVR was observed when compared with healthy controls (De Chiara et al., 1993; Fülesdi et al., 1997). In this diabetes subtype CVR decreased parallel with disease duration and showed a positive relationship with other vascular complications such as microalbuminuria and retinopathy (Fülesdi et al., 1997). Similarly, Rodriguez et al. (1993) also detected a negative correlation between basal global CBF and disease duration in patients with type 1 diabetes. Further studies proved that CVR is independent of the actual glucose and insulin levels, and the severity of diabetic neuropathy (Fülesdi et al., 1999; Hidasi et al., 2002). CVR is also decreased in type 2 diabetes mellitus with longer disease duration (Fülesdi et al., 1999).

#### Systemic lupus erythematosous

Small vessel complications in systemic lupus erythematosous (SLE) are well-known phenomena. Csépány *et al.* (1995) and Settakis *et al.* (2002) detected a significant decrease in CRC in patients suffering from longlasting SLE. Patients with serious neurologic symptoms and magnetic resonance imaging (MRI) abnormalities showed a significantly lower response to AZ in the affected side than in the non-affected hemisphere. A case of a patient suffering from SLE was also decribed by Grunwald *et al.* (1995). In this report PET showed no major abnormalities, but AZ-SPECT revelaed a marked reduction in the cortical CVR.

#### Leukoaraiosis

Isaka *et al.* (1994) investigated a group of patients with cerebrovascular risk factors and asymptomatic periventricular hyperintensities on MRI. They detected a decreased CRC in the cerebral cortex, and suggested that this might be due to atherosclerotic damage of the cortical arterioles. Turc *et al.* (1994) performed SPECT-AZ tests in a patient group suffering from leukoaraiosis as diagnosed by MRI and could not detect any differences in the vasodilatory answer between the control and the leukoaraiosis group. AZ reactivity was normal in patients with leucoaraiosis alone and a decreased vasomotor reactivity could only be detected if leucoa-

raiosis was accompanied by lacunar infarctions (Mochizuki et al., 1997; Oishi et al., 1998; Ioshi and Mochizuki, 1999).

#### Migraine

The results of vasoreactivity of migraineurs have so far been contradictory. Some authors, using CO2 inhalation, reported increased reactivity (Thie et al., 1990; Thomas et al., 1990), whereas others, using AZ (Schlake et al., 1992; Valikovics et al., 1996a), did not. Schlake et al. (1992) performed SPECT before and after intravenous administration of AZ in 20 patients suffering from migraine with aura. They found some hypoperfused areas in the baseline SPECT, which did not show perfusion increase after administration of AZ. They conluded that this test could be useful in the differential diagnosis of TIAs and migraine attacks. Valikovics et al. (1996a) were also not able to detect any difference between CRC of migraineurs and that of healthy subjects. Due to these conflicting results AZ tests in migraine may only help in better understanding the pathophysiologic alterations during the attacks.

#### Familiar hypercholesterinemia

Hypercholesterinemia is a minor risk factor for cerebrovascular diseases. Rodriguez *et al.* (1994) investigated a group of 15 patients with SPECT-AZ tests. CRC was normal in this patient group. Others, using transcranial Doppler, could not detect any differences between the CVR capacity of hypercholesterolemic patients and that of the normal subjects (Kerenyi *et al.*, 2000).

# AZ tests: present and future

Testing of the CRC using AZ has been used for more than 15 years. The data from various AZ studies have provided information mainly about the pathophysiologic background of different vascular diseases, but no clear evidence exists as to whether a decreased or impaired reactivity is an independent risk factor for ischemic cerebrovascular events or therapeutic decisions. Testing with AZ is an useful tool for detecting the altered cerebrovascular reactivity in different diseases. It is able to detect small vessel diseases in the brain in early preclinical phase and it also allows the measurement of hemodynamic consequences in large cerebral artery obstructions. Changes in cerebral vasomotor reactivity can be sensitively followed by non-invasive transcranial Doppler-AZ tests.

Before CRC testing using AZ can be accepted as routine diagnostic method, the following issues should be settled: Is the impaired CVR an independent risk factor for ischemic cerebrovascular events? Can we select high-risk patients using this test, who might benefit from carotid surgery? Prospective studies of sufficient size and with sufficiently long follow-up should establish the first point and randomized controlled studies may prove the second one.

#### References

- Barnett HJ, Sackett D, Taylor DW *et al.* (1987). Are the results of the extracranial–intracranial bypass trial general-izable? *N Eng J Med* **316**:820–824.
- Barzó P, Vörös E, Bodosi M (1996). Use of transcranial Doppler sonography and acetazolamide test to demonstrate changes in cerebrovascular reserve capacity following carotid endarterectomy. *Eur J Vasc Endovasc Surg* **11**:83–89.
- Batjer HH, Devous MD, Purdy PD Sr, Mickey B, Bonte FJ, Samson D (1988). Improvement in regional cerebral blood flow and cerebral vasoreactivity after extracranial-intracranial arterial bypass. *Neurosurgery* 22:913–919.
- Bentsen N, Larsen BO, Lassen NA (1975). Chronically impaired autoregulation of cerebral blood flow in long-term diabetics. *Stroke* 6:497–502.
- Bickler PE, Litt L, Severinghaus JW (1988a). Effects of acetazolamide on cerebrocortical NADH and blood volume. J Appl Physiol 65:428–433.
- Bickler PE, Litt L, Banville DL, Severinghaus JW (1988b). Effect of acetazolamide on cerebral acid-base balance. *J Appl Physiol* **65**:422–427.
- Bonte FJ, Devous MD, Reisch JS (1998). The effect of acetazolamide on regional cerebral blood flow in normal human subjects as measured by single-photon emission computed tomography. *Invest Radiol* **23:**564–68.
- Bornstein NM, Gur Az, Geyer O, Almog Y (2000). Vasomotor reactivity in the ophthalmic artery: different from or similar to intracerebral vessels? *Eur J Ultrasound* 11:1–6.
- Brierly JB, Cooper JE (1962). Cerebral complications of hypotensive anesthesia in healthy adult. *J Neurol Neurosurg Psychiatry* **25**:24–30.
- Burt RW, Witt RM, Cikrit DF, Reddy RV (1992). Carotid artery disease: evaluation with acetazolamide-enhanced Tc-99m HMPAO SPECT. *Radiology* **182:**461–466.
- Chimowitz MI, Furlan AJ, Jones SC *et al.* (1993). Transcranial Doppler assessment of cerebral perfusion reserve in patients with carotid occlusive disease and no evidence of cerebral infarction. *Neurology* **43**:353–357.
- Chollet F, Celsis P, Clanet M, Guiraud-Chaumeil B, Rascol A, Marc-Vergnes JP (1989). SPECT study of cerebral blood flow reactivity after acetazolamide in patients with transient ischemic attacks. *Stroke* **20**:458–464.
- Cikrit DF, Burt RW, Dalsing MC *et al.* (1992). Acetazolamide enhanced single photon emission computed tomography (SPECT) evaluation of cerebral perfusion before and after carotid endarterectomy. *J Vasc Surg* **15**:747–753.
- Cote R, Barnett HJM, Taylor DW (1983). Internal carotid artery occlusion: a prospective study. *Stroke* 14:898–902.
- Csépány T, Valikovics A, Fülesdi B, Kiss E, Szegedi G, Csiba L (1994). Cerebral systemic lupus erythematosus (letter). *Lancet* **343**:1103.
- Csépány T, Valikovics A, Fülesdi B, Kiss E, Szegedi Gy, Csiba L (1995). Transcranial Doppler may reveal asymp-

tomatic cerebral vasculopathy in systemic lupus erythematosus. *Cerebrovascular Diseases* **5**:178–181.

- Dahl A, Lindegaard KF, Russell D *et al.* (1992). A comparison of transcranial Doppler and cerebral blood flow studies to assess cerebral vasoreactivity. *Stroke* **23**:15–19.
- Dahl A, Russell D, Nyberg-Hansen R, Rootwelt K, Mowinckel P (1994). Simultaneous assessment of vasoreactivity using transcranial Doppler ultrasound and cerebral blood flow in healthy subjects. J Cereb Blood Flow Metab 14:974–981.
- Dahl A, Russell D, Rootwelt K, Nyberg-Hansen R, Kerty E (1995). Cerebral vasoreactivity assessed with transcranial Doppler and regional cerebral blood flow measurements. Dose, serum concentration, and time course of the response to acetazolamide. *Stroke* 26:2302–2306.
- De Chiara S, Mancini M, Vaccaro O (1993). Cerebrovascular reactivity by transcranial Doppler-ultrasonography in insulin-dependent diabetic patients. *Cerebrovasc Dis* 3:111–115.
- Demarin V, Rundek T, Despot I, Podobnik-Sarkanji S, Thaller N (1993). Importance of the evaluation of cerebral vasoreactive capacity in the indication for carotid endarterectomy. *Angiologia* 45:10–15.
- Dormehl IC, Oliver DW, Hugo N (1993). Dose response from pharmacological interventions for CBF changes in a baboon model using 99Tcm-HMPAO and SPECT. *Nucl Med Commun* 14:573–577.
- Droste DW, Harders AG, Rastogi E (1989). A transcranial Doppler study of blood flow velocity in the middle cerebral arteries performed at rest and during mental activities. *Stroke* **20**:1005–1011.
- Durham SR, Smith HA, Rutigliano MJ (1991). Assessment of cerebral vasoreactivity and stroke risk using Xe-CT acetazolamide challenge (abstract). *Stroke* **22:**138.
- Dyken M, Klatte E, Kolar OJ, Surgeon C (1974). Complete occlusion of the common or internal carotid artery: clinical significance. *Arch Neurol* **30**:343–346.
- Ehrenreich DL, Burns RA, Alman RW, Fazekas JF (1961). Influence of acetazolamide on cerebral blood flow. Arch Neurol 5:125–130.
- Ficzere A, Valikovics A, Fülesdi B, Juhasz A, Czuriga I, Csiba L (1997). Cerebrovascular reactivity in hypertensive patients. A transcranial Doppler study. J Clin Ultrasound 25:383–389.
- Friberg L, Kastrup J, Rizzi D, Jensen JB, Lassen NA (1990). Cerebral blood flow and end-tidal PCO2 during prolonged acetazolamide treatment in humans. *Am J Physiol* 258:954– 959.
- Fülesdi B, Limburg M, Bereczki D *et al.* (1997). Impairment of cerebrovascular reactivity in long-term type 1 diabetes. *Diabetes* **46**:1840–1845.
- Fülesdi B, Limburg M, Bereczki D et al. (1999). Cerebrovascular reactivity and reserve capacity in type II diabetes mellitus. J Diabetes Complications 13:191–199.
- Fülesdi B, Limburg M, Bereczki D et al. (1999). No relationship between cerebral blood flow velocity and cerebrovascular reserve capacity and contemporaneously measured glucose and insulin concentrations in diabetes mellitus. Acta Diabetol 36:191–195.
- Furlan AJ, Whisnant JP, Baker HL (1980). Long-term prognosis after carotid artery occlusion. *Neurology* 30:986–988.
- Gambhir S, Inao S, Tadokoro M, Nishino M, Ito K, Ishigaki T, Kuchiwaki H, Yoshida J (1997). Comparison of vasodilatory effect of carbon dioxide inhalation and

intravenous acetazolamide on brain vasculature using positron emission tomography. *Neurol Res* **19:**139–144.

- George B, Mourier KL, Lot G (1992). Cerebral blood flow in the determination of vasospasm and surgical decision. *Neurochirurgie* **38**:141–144.
- Giacobini E (1962). A cytochemical study of the localisation of carbonic anhydrase in the nervous system. *J Neurochem* **9**:169–177.
- Gratzl O, Rem J, Mueller HR, Radue EW, Mueller-Brand J (1990). Cerebral blood flow and common carotid flow in neurologically asymptomatic carotid endarterectomy patients. *Neurol Res* **12**:26–28.
- Grieb P (1990). Effect of acetazolamide on brain intracellular pH (letter). *J Cereb Blood Flow Metab* **10**:588–589.
- Grunwald F, Schomburg A, Badali A, Ruhlmann J, Pavic L, Biersack HJ (1995). <sup>18</sup>FDG PET and acetazolamideenhanced 99mTC-HMPAO SPET in systemic lupus erythematosus. *Eur J Nucl Med* 22:1073–1077.
- Gur AY, Bova I, Bornstein NM (1996). Is impaired cerebral vasomotor reactivity a predictive factor of stroke in asymptomatic patients? *Stroke* **27**:2188–2190.
- Hackett PH, Roach RC, Harrison GL, Schoene RB, Mills WJ Jr (1987). Respiratory stimulants and sleep periodic breathing at high altitude. Almitrine versus acetazolamide. *Am Rev Respir Dis* 135:896–898.
- Hamann GF, Stoll M, Jost V, Bompotti UA, Fitridge R, Schimrigk K (1996). Time course of acetazolamide effect in normal persons. J Neuroimaging 6:29–31.
- Hartl WH, Janssen I, Fürst H (1994). Effect of carotid endarterectomy on patterns of cerebrovascular reactivity in patients with unilateral carotid artery stenosis. *Stroke* **25**:1952–1957.
- Hasegawa Y, Yamaguchi T (1993). Long-term prognosis and blood flow reactivity to acetazolamide in atherothrombotic brain ischemia. *Rinsho Shinkeigaku* **33**:169–174.
- Hasegawa Y, Yamaguchi T, Tsuchiya T, Minematsu K, Nishimura T (1992). Sequential change of hemodynamic reserve in patients with major cerebral artery occlusion or severe stenosis. *Neuroradiology* **34**:15–21.
- Hashikawa K, Matsumoto M, Moriwaki H, Oku N, Okazaki Y, Uehara T, Handa N, Kusuoka H, Kamada T, Nishimura T (1994). Split dose iodine-123-IMP SPECT: sequential quantitative regional cerebral blood flow change with pharmacological intervention. *J Nucl Med* **35**:1226–1233.
- Hauge A, Nicolaysen G, Thoresen M (1983). Acute effects of acetazolamide on cerebral blood flow in man. *Acta Physiol Scand* 117:233–239.
- Hayners RB, Sackett D, Taylor DW (1986). Extracranialintracranial arterial bypass (letter). *N Engl J Med* **314:**1193.
- Herold S, Brown MM, Frackowiak RS, Mansfield AO, Thomas DJ, Marshall J (1988). Assessment of cerebral haemodynamic reserve: correlation between PET parameters and CO<sub>2</sub> reactivity measured by the intravenous <sup>133</sup>xenon injection technique. *J Neurol Neurosurg Psychiatry* **51**:1045–1050.
- Heuser D, Astrup J, Lassen NA, Betz BE (1975). Brain carbonic acid acidosis after acetazolamide. *Acta Physiol Scand* **93:**385–390.
- Hidasi E, Káplár M, Diószeghy P et al. (2002). No correlation between impairment of cerebrovascular reserve capacity and electrophysiologically assessed severity of neuropathy

in non-insulin dependent diabetes mellitus. J Diabetes Complications 16:228–234.

- Hojer-Pedersen E (1987). Effect of acetazolamide on cerebral blood flow in subacute and chronic cerebrovascular disease. *Stroke* **18**:887–891.
- Holzschuh M, Brawanski A, Ullrich W, Meixensberger J (1991). Cerebral blood flow and cerebrovascular reserve 5 years after EC-IC bypass. *Neurosurg Rev* 14:275–278.
- Huang SY, McCullough RE, McCullough RG *et al.* (1988). Usual clinical dose of acetazolamide does not alter cerebral blood flow velocity. *Respir Physiol* **72:**315–326.
- Ioshi M, Mochizuki Y (1999). Differences in regional cerebral blood flow in two types of lecoaraiosis. J Neurol Sci 164:129–133.
- Isaka Y, Okamoto M, Ashida K, Imaizumi M (1994). Decreased cerebrovascular dilatory capacity in subjects with asymptomatic periventricular hyperintensities. *Stroke* 25:375–381.
- Ishikawa T, Yasui N, Suzuki A, Hadeishi H, Shishido F, Uemura K (1992). STA-MCA bypass surgery for internal carotid artery occlusions – comparative follow-up study. *Neurol Med Chir Tokyo* 32:5–9.
- Kanno I, Uemura K, Higano S *et al.* (1988). Oxygen extraction fraction at maximally vasodilated tissue in the ischemic brain estimated from the regional CO<sub>2</sub> responsiveness measured by positron emission tomography. *J Cereb Blood Flow Metab* **8**:227–235.
- Karnik R, Valentin A, Winkler WB, Khaffaf N, Donath P, Slany J (1996). Sex-related differences in acetazolamideinduced cerebral vasomotor reactivity. *Stroke* 27:56–58.
- Kashimada A, Machida K, Honda N, Mamiya T, Takahashi T, Kamano T, Inoue Y, Osada H (1994). Measurement of cerebral blood flow in normal subjects by phase contrast MR imaging. *Nippon Igaku Hoshasen Gakkai Zasshi* 25:1116–1125.
- Kerenyi LL, Fulesdi B, Ficzere A *et al.* (2000). Cerebrovascular reserve capacity in patients with hyperlipidemia. *J Clin Ultrasound* **28**:115–121.
- Kitahara T, Yamashita T, Kashiwagi S, Kawakami N, Ishihara H, Ito H (1996). Haemodynamics of hypertensive putaminal hemorrhage evaluated by Xenon-enhanced computed tomography and acetazolamide test. *Acta Neurol Scand* **166**:139–143.
- Kjällquist A, Nardini M, Siesjö BK (1969). The effect of acetazolamide upon tissue concentrations of bicarbonate, lactate and pyruvate in the cat brain. *Acta Physiol Scand* **77:**241–251.
- Kleiser B, Widder B (1992). Course of carotid artery occlusions with impaired cerebrovascular reactivity. *Stroke* **23**:171–174.
- Knop J, Thie A, Fuchs C, Siepmann G, Zeumer H (1992). 99mTc-HMPAO-SPECT with acetazolamide challenge to detect hemodynamic compromise in occlusive cerebrovascular disease. *Stroke* 23:1733–1742.
- Kreisig T, Schmiedek P, Leinsinger G, Einhaupl K, Moser E (1987). <sup>133</sup>Xe-DSPECT: normal values of resting cerebral blood flow and reserve capacity. *Nuklearmedizin* 26:192–197.
- Kuroda S, Kamiyama H, Abe H, Houkin K, Isobe M, Mitsumori K (1993). Acetazolamide test in detecting reduced cerebral perfusion reserve and predicting long-term prognosis in patients with internal carotid artery occlusion. *Neurosurgery* **32**:912–918.
- Kuroda S, Houkin K, Kamiyama H, Mitsumori K, Iwasaki Y, Abe H (2001). Long-term prognosis of medically treated

patients with internal carotid or middle cerebral artery occlusion. *Stroke* **32:**2110–2116.

- Lassen NA, Friberg L, Kastrup J, Rizzi D, Jensen JJ (1987). Effects of acetazolamide on cerebral blood flow and brain tissue oxygenation. *Postgrad Med J* 63:185–187.
- Leblanc R, Tyler JL, Mohr G *et al.* (1987). Hemodynamic and metabolic effects of cerebral revascularisation. *J Neurosurg* **66**:529–535.
- Leinsinger G, Schmiedek P, Kreisig T, Einhaupl K, Bauer W, Moser E (1988). 133Xe-DSPECT: significance of the cerebrovascular reserve capacity for the diagnosis and therapy of chronic cerebral ischemia. *Nuklearmedizin* **27**:127–134.
- Lord RS, Yeates M, Fernandes V *et al.* (1988). Cerebral perfusion defects, dysautoregulation and carotid stenosis. *J Cardiovasc Surg Torino* **29:**670–675.
- Lord RS, Reid CV, Ramsay SC, Yeates MG (1992). Unilateral carotid stenosis and impaired cerebral hemispheric vascular reserve. *Ann Vasc Surg* **6:**438–442.
- Maeda H, Matsumoto M, Handa N *et al.* (1994). Reactivity of cerebral blood flow to carbon dioxide in hypertensive patients: evaluation by the transcranial Doppler method. *J Hypertens* **12**:191–197.
- Markus H, Cullinane M (2001). Severely impaired cerebrovascular reactivity predicts stroke and TIA risk in patients with carotid artery stenosis and occlusion. *Brain* **124**:457– 467.
- Mendelow AD, Graham D, Tuor UI, Fitch W (1987). The hemodynamic effects of internal carotid artery stenosis and occlusion. J Neurosurg 66:755–763.
- Millar-Craig MW, Bishop CN, Raftery EB (1978). Circadian variation of blood-pressure. *Lancet* 1:795–797.
- Mithoefer JC, Mayer PW, Stocks JF (1957). Effect of carbonic anhydrase inhibition on the cerebral circulation of the anesthetised dog. *Fed Proc* **16**:88–89.
- Mochizuki Y, Oishi M, Takasu T (1997). Cerebral blood flow in single and multiple lacunar infarctions. *Stroke* 28:1458– 1460.
- Mourier KL, George B, Raggueneau JL *et al.* (1991). Value of the measurement of cerebral blood flow before and after diamox injection in predicting clinical vasospasm and final outcome in aneurysmal subarachnoid hemorrhage. *Neurochirurgie* **37**:318–322.
- Muller M, Voges M, Piepgras U, Schimrigk K (1995). Assessment of cerebral vasomotor reactivity by transcranial Doppler ultrasound and breath-holding. A comparison with acetazolamide as Vasodilatory stimulus. *Stroke* **26**:96– 100.
- Nighoghossian N, Trouillas P, Philippon B, Itti R, Adeleine P (1994). Cerebral blood flow reserve assessment in symptomatic versus asymtomatic high-grade internal carotid artery stenosis. *Stroke* 25:1010–1013.
- Norrving B, Nilsson B, Cronquist S (1981). Cerebral ischemic symptoms in carotid artery occlusion. Role of hemodynamic factors. *Neurol Res* 3:125–138.
- North American Symptomatic Carotid Endarterectomy Trial Collaboration (1991). Beneficial effect of carotid endarterectomy in asymptomatic patients with high-grade carotid stenosis. *N Engl J Med* **325**:445–453.
- Oishi M, Mochizuki Y, Takasu T (1998). Blood flow differences between leuko-araiosis with and without lacunar infarction. *Can J Neurol Sci* **25**:70–75.
- Oláh L, Valikovics A, Bereczki D, Fülesdi B, Munkacsy CS, Csiba L (2000). Gender-related differences in acetazola-

mide-induced cerebral vasodilatory response: a transcranial Doppler study. *J Neuroimaging* **10**:151–156.

- Orosz L, Fülesdi B, Hoksbergen A *et al.* (2002). Assessment of cerebrovascular reserve capacity in asymptomatic and symptomatic, hemodynamically significant carotid stenoses and occlusions. *Surg Neurol* **57**:333–339.
- Patrick JT, Fritz JV, Adamo JM, Dandonna P (1996). Phasecontrast magnetic resonance angiography for the determination of cerebrovascular reserve. J Neuroimaging 6:137–143.
- Piepgras A, Schmiedek P, Leinsinger G, Haberl RL, Kirsch CM, Einhaupl KM (1990). A simple test to assess cerebrovascular reserve capacity using transcranial Doppler sonography and acetazolamide. *Stroke* 21:1306–1311.
- Posner JB, Plum F (1960). The toxic effects of carbon dioxide and acetazolamide in hepatic encephalopathy. J Clin Invest 39:1246–1258.
- Powers WJ (1991). Cerebral hemodynamics in ischemic cerebrovascular disease. *Ann Neurol* **29**:231–240.
- Powers WJ, Press GA, Grubb RL Jr, Gado M, Raichle ME (1987). The effect of hemodynamically significant carotid artery disease on the hemodynamic status of the cerebral circulation. *Ann Intern Med* **106**:27–35.
- Powers WJ, Grubb RL JR, Raichle ME (1989a). Clinical results of extra-intracranial bypass surgery in patients with hemodynamic cerebrovascular disease. J Neurosurg 70:61–67.
- Powers WJ, Tempel LW, Grubb RL (1989b). Influence of cerebral hemodynamics on stroke risk: one year follow-up of 30 medically treated patients. *Ann Neurol* **25**:325–331.
- Ramsay SC, Yeates MG, Lord RS *et al.* (1991). Use of technetium-HMPAO to demonstrate changes in cerebral blood flow reserve following carotid endarterectomy. *J Nucl Med* 32:1382–1386.
- Ridderstrále Y, Hanson M (1985). Histochemical study of the distribution of carbonic anhydrase in the cat brain. *Acta Physiol Scand* **124**:557–564.
- Ringelstein EB, Zeumer H, Angelou D (1983). The pathogenesis of stroke from internal carotid artery occlusion. Diagnostic and therapeutical implications. *Stroke* 14:867– 875.
- Ringelstein EB, Van-Eyck S, Mertens I (1992). Evaluation of cerebral vasomotor reactivity by various vasodilating stimuli: comparison of CO2 to acetazolamide. J Cereb Blood Flow Metab 12:162–168.
- Rodriguez G, Nobili F, Celestino MA *et al.* (1993). Regional cerebral blood flow and cerebrovascular reactivity in IDDM. *Diabetes Care* **16**:462–468.
- Rodriguez G, Bertolini S, Nobili F *et al.* (1994). Regional cerebral blood flow in familiar hypercholesterinemia. *Stroke* 25:831–836.
- Rosenkranz K, Hierholzer J, Langer R, Hepp W, Palenker J, Felix R (1992). Acetazolamide stimulation test in patients with unilateral internal carotid artery obstructions using transcranial Doppler and 99mTc-HMPAO-SPECT. *Neurol Res* 14:135–138.
- Ruff RL, Talman WT, Petito F (1981). Transient ischemic attacks associated with hypotension in hypertensive patients with carotid artery stenosis. *Stroke* **12**:353–355.
- Russell D, Dybevold S, Kjartansson O, Nyberg-Hansen R, Rootwelt K, Wiberg J (1990). Cerebral vasoreactivity and blood flow before and 3 months after carotid endarterectomy. *Stroke* 21:1029–1032.
- Sabatini U, Celsis P, Viallard G, Rascol A, Marc-Vergnes JP (1991). Quantitative assessment of cerebral blood volume

by single-photon emission computed tomography. *Stroke* **22**:324–330.

- Sbarigia E, Speziale F, Giannoni MF, Colonna M, Panico MA, Fiorani P (1993). Post-carotid endarterectomy hyperperfusion syndrome: preliminary observations for identifying at risk patients by transcranial Doppler sonography and the acetazolamide test. *Eur J Vasc Surg* **7**:252–256.
- Schlake HP, Bottger IG, Grotemeyer KH, Husstedt IW, Oberwittler C, Schober O (1992). The influence of acetazolamide on cerebral low-flow regions in migraine – an interictal 99mTc-HMPAO SPECT study. *Cephalalgia* 12:284–288.
- Schneider PA, Rossman ME, Bernstein EF, Torem S, Ringelstein EB, Otis SM (1988). Effect of internal carotid artery occlusion on intracranial hemodynamics. *Stroke* 19:589–593.
- Schomer DF, Marks MP, Steinberg GK *et al.* (1994). The anatomy of the posterior communicating artery as a risk factor for ischemic cerebral infarction. *N Engl J Med* **330:**1565–1570.
- Schroeder T, Sillesen H, Engell HC (1987). Hemodynamic effect of carotid endarterectomy. *Stroke* 18:204–209.
- Settakis G, Lengyel A, Molnár CS, Bereczki D, Csiba L, Fülesdi B (2002). Transcranial Doppler study of the cerebral hemodynamic changes during breath holding and hyperventilations tests. *J Neuroimaging* **12**:252–258.
- Severinghaus JW, Cotev S (1968). Carbonic acidosis and cerebral vasodilatation after diamox. *Scand J Clin Lab Invest* **1**:102.
- Shinoda J, Kimura T, Funakoshi T, Araki Y, Imao Y (1991). Acetazolamide reactivity on cerebral blood flow in patients with subarachnoid haemorrhage. *Acta Neurochir Wien* 109:102–108.
- Silvestrini M, Vernieri F, Pasqualetti P et al. (2000). Impaired cerebral vasoreactivity and risk of stroke in patients with asymptomatic carotid artery stenosis. JAMA 284:959–960.
- Sorteberg W, Lindegaard KF, Rootwelt K *et al.* (1989). Effect of acetazolamide on cerebral artery blood velocity and regional cerebral blood flow in normal subjects. *Acta Neurochir Wien* **97**:139–145.
- Steiger HJ, Aaslid R, Stooss R (1993). Dynamic computed tomographic imaging of regional cerebral blood flow and blood volume. A clinical pilot study. *Stroke* 24:591–597.
- Sullivan HG, Kingsbury TB IV, Morgan ME *et al.* (1987). The rCBF response to Diamox in normal subjects and cerebrovascular disease patients. *J Neurosurg* **67**:525–534.
- Sunada I (1989). Measurement of cerebral blood flow by single photon emission computed tomography in cases of internal carotid artery occlusion. *Neurol Med Chir (Tokyo)* 29:496–502.
- Szabó S, Sheth RN, Novák L, Rózsa L, Ficzere A (1997). Cerebrovascular reserve capacity many years after vasospasm due to aneurysmal subarachnoid hemorrhage. *Stroke* 28:2479–2482.
- The EC-IC Bypass Study Group (1985). Failure of extracranial-intracranial bypass to reduce the risk of ischemic stroke. *N Engl J Med* **313**:1191–1200.
- Thie A, Fuhlendorf A, Spitzer K, Kunze K (1990). Transcranial Doppler evaluation of common and classic migraine. Part I. Ultrasonic feature during the headache-free period. *Headache* **30**:201–208.
- Thomas TD, Harpold GJ, Troost BT (1990). Cerebral vascular reactivity in migraineurs as measured by transcranial Doppler ultrasound. *Cephalalgia* **10**:95–99.

- Turc JD, Chollet F, Berry I (1994). Cerebral blood flow, cerebral blood flow reactivity to acetazolamide, and cerebral blood volume in patients with leukoaraiosis. *Cerebrovasc Dis* **4**:287–293.
- Ulrich PT, Becker T, Kempski OS (1995). Correlation of cerebral blood flow and MCA flow velocity measured in healthy volunteers during acetazolamide and CO<sub>2</sub> stimulation. *J Neurol Sci* **129**:120–130.
- Valikovics A, Olah L, Fülesdi B *et al.* (1996a). Cerebrovascular reactivity measured by transcranial Doppler in migraine. *Headache* **36**:323–328.
- Valikovics A, Oláh L, Fülesdi B, Munkácsy CS, Csiba L (1996b). Vasoreactivity changes of healthy volunteers investigated by transcranial Doppler. *Clin. Neurosci (Hungarian)* 49:30–35.
- Vorstrup S, Henriksen L, Paulson OB (1984). Effect of acetazolamide on cerebral blood flow and cerebral metabolic rate for oxygen. J Clin Invest 74:1634–1639.
- Vorstrup S, Brun B, Lassen NA (1986). Evaluation of the cerebral vasodilatory capacity by the acetazolamide test before EC-IC bypass surgery in patients with occlusion of the internal carotid artery. *Stroke* **17**:1291–1298.
- Vorstrup S, Boysen G, Brun B, Engell HC (1987). Evaluation of the regional cerebral vasodilatory capacity before carotid endarterectomy by the acetazolamide test. *Neurol Res* **9**: 10–18.
- Vorstrup S, Jensen KE, Thomsen C, Henriksen O, Lassen NA, Paulson OB (1989). Neuronal pH regulation: constant normal intracellular pH is maintained in brain during low

extracellular pH induced by acetazolamide – <sup>131</sup>P NMR study. J Cereb Blood Flow Metab **9:**417–421.

- Vorstrup S, Zbornikova V, Sjoholm H, Skoglund L, Ryding E (1992). CBF and transcranial Doppler sonography during vasodilatory stress tests in patients with common carotid artery occlusion. *Neurol Res* 14:31–38.
- West DA, Leppla DC, Simard JM (1992). Effects of external pH on ionic currents in smooth muscle cells from the basilar artery of the guinea pig. *Circ Res* **71**:201–209.
- Wiart M, Berthezéne Y, Adeleine P *et al.* (2000). Vasodilatory response of border zones to acetazolamide before and after endarterectomy. *Stroke* **31**:1561–1565.
- Widder B, Kleiser B, Krapf H (1994). Course of cerebrovascular reactivity in patients with carotid artery occlusions. *Stroke* **25**:1963–1967.
- Wilkinson HA (1989). Cerebral blood flow response to acetazolamide (letter). J Neurosurg 70:156.
- Yamashita T, Kashiwagi S, Nakano S et al. (1991). The effect of EC-IC bypass surgery on resting cerebral blood flow and cerebrovascular reserve capacity studied with stable XE-CT and acetazolamide test. *Neuroradiology* 33:217–222.
- Yamashita T, Hayashi M, Kashiwagi S et al. (1992). Cerebrovascular reserve capacity in ischemia due to occlusion of a major arterial trunk: studies by Xe-CT and the acetazolamide test. J Comput Assist Tomogr 16:750–755.
- Yonas H, Smith HA, Durham SR, Pentheny SL, Johnson DW (1993). Increased stroke risk predicted by compromised cerebral blood flow reactivity. *J Neurosurg* **79:**483–489.